



Integration of gray matter nodules into functional cortical circuits in periventricular heterotopia

Joanna A. Christodoulou^{a,b}, Mollie E. Barnard^{c,d}, Stephanie N. Del Tufo^{a,b}, Tami Katzir^e, Susan Whitfield-Gabrieli^{a,b}, John D.E. Gabrieli^{a,b}, Bernard S. Chang^{c,d,*}

^a Department of Brain and Cognitive Sciences, Massachusetts Institute of Technology, Cambridge, MA, USA

^b McGovern Institute for Brain Research, Massachusetts Institute of Technology, Cambridge, MA, USA

^c Comprehensive Epilepsy Center, Department of Neurology, Beth Israel Deaconess Medical Center, Boston, MA, USA

^d Department of Neurology, Harvard Medical School, Boston, MA, USA

^e Department of Learning Disabilities, University of Haifa, Haifa, Israel

ARTICLE INFO

Article history:

Received 30 July 2013

Accepted 27 August 2013

Available online 3 October 2013

Keywords:

Malformation

Migration

Epilepsy

Dyslexia

Connectivity

ABSTRACT

Alterations in neuronal circuitry are recognized as an important substrate of many neurological disorders, including epilepsy. Patients with the developmental brain malformation of periventricular nodular heterotopia (PNH) often have both seizures and dyslexia, and there is evidence to suggest that aberrant neuronal connectivity underlies both of these clinical features. We used task-based functional MRI (fMRI) to determine whether heterotopic nodules of gray matter in this condition are integrated into functional cortical circuits. Blood oxygenation level-dependent (BOLD) fMRI was acquired in eight participants with PNH during the performance of reading-related tasks. Evidence of neural activation within heterotopic gray matter was identified, and regions of cortical coactivation were then mapped systematically. Findings were correlated with resting-state functional connectivity results and with performance on the fMRI reading-related tasks. Six participants (75%) demonstrated activation within at least one region of gray matter heterotopia. Cortical areas directly overlying the heterotopia were usually coactivated (60%), as were areas known to have functional connectivity to the heterotopia in the task-free resting state (73%). Six of seven (86%) primary task contrasts resulted in heterotopia activation in at least one participant. Activation was most commonly seen during rapid naming of visual stimuli, a characteristic impairment in this patient population. Our findings represent a systematic demonstration that heterotopic gray matter can be metabolically coactivated in a neuronal migration disorder associated with epilepsy and dyslexia. Gray matter nodules were most commonly coactivated with the anatomically overlying cortex and other regions with resting-state connectivity to heterotopia. These results have broader implications for understanding the network pathogenesis of both seizures and reading disabilities.

© 2013 Elsevier Inc. All rights reserved.

1. Introduction

Aberrant neuronal circuitry is recognized as an important underlying substrate of epilepsy and other neurological disorders [1,2]. For example, in mesial temporal sclerosis, one of the most common pathologies seen in focal epilepsy in adults, aberrant sprouting of axons from hippocampal dentate granule cells has been identified and may play a role in epileptogenesis [3,4]. Similarly, one of the most prevalent learning disabilities in the general population, dyslexia, has been associated with defects in corticocortical tracts through the cerebral white matter, and these circuit changes may be the underlying anatomical basis for difficulties with reading fluency [5].

The unique developmental brain malformation of periventricular nodular heterotopia (PNH) has served as a model disorder for aberrant circuitry in neurological disease [6,7]. The disorder is characterized anatomically by nodules of misplaced gray matter that line the walls of the lateral ventricles; in the classic diffuse form of PNH, the nodules are bilateral and often so numerous as to be confluent [8]. The most commonly identified genetic cause of bilateral diffuse PNH is a null mutation in the *FLNA* gene, which encodes a cytoskeletal actin-binding protein, and the developmental defect appears to involve a disruption in radial neuronal migration from the ventricular zone outward toward the cortical plate [9].

One of the remarkable clinical features of PNH is that most patients with this disorder have average cognitive abilities, despite the striking change in gray matter architecture [8]. However, a majority of individuals with PNH have a singular form of dyslexia in which reading fluency is the primary deficit and not phonological awareness (which is impaired in most individuals with developmental dyslexia) [10]. Interestingly, the degree of white matter microstructural integrity loss in PNH,

* Corresponding author at: Comprehensive Epilepsy Center, E/KS-457, Beth Israel Deaconess Medical Center, 330 Brookline Ave, Boston, MA 02215, USA. Fax: +1 617 667 7919.

E-mail address: bchang@bidmc.harvard.edu (B.S. Chang).

presumably caused by the presence of the periventricular nodules, correlates with the degree of reading dysfluency, likely because critical corticocortical tracts required for fluent processing of visual stimuli are disrupted [11].

There also is growing evidence that aberrant circuitry in PNH is associated with the epilepsy that clinically characterizes this condition. Electroencephalographic spike-triggered fMRI acquisition has shown that heterotopia and the overlying cortex can be simultaneously active in association with interictal epileptiform discharges [12]. We have previously shown that there is widespread aberrant structural and functional connectivity between heterotopia and the overlying cortex in patients with PNH and that the degree of aberrant functional connectivity is greater among those with longer durations of epilepsy [13]. This work suggests a link between the process of aberrant circuit formation and the process of epilepsy progression over time.

In this study, we sought to use task-based fMRI in a cohort of participants with PNH to establish the neural basis of reading-related tasks in this disorder, since reading skills are selectively impaired in this population. In particular, we hypothesized that regions of periventricular gray matter heterotopia are integrated into functional circuits with the overlying cortex and contribute to the behavioral reading characteristics of PNH.

2. Material and methods

2.1. Participant selection

Participants with PNH were drawn from a cohort of individuals who had participated in a prior connectivity imaging study of this disorder [13]; all participants had been recruited from a research database of patients with malformations of cortical development, from a clinical database of patients with epilepsy at our institution, and through research referrals from clinical neurologists. Patients with a neuroimaging-confirmed diagnosis of PNH based on the presence of at least two visible nodules of heterotopic gray matter adjacent to the lateral ventricle, each seen on more than one plane of sequence and on at least two consecutive images in one of those planes, were eligible to be enrolled. Those with prior brain surgery, inability to tolerate MRI, or a specific MRI contraindication as set forth in standard protocols of our institutions were excluded, as were pregnant women because of a lack of definitive information on fetal safety in MRI. All participants were required to be native English speakers and have an intelligence quotient > 70 in order to participate. All participants were right-handed [14].

Participants completed a behavioral testing session at the Massachusetts Institute of Technology (MIT) and an MRI scanning session at the Athinoula A. Martinos Imaging Center, McGovern Institute for Brain Research at MIT. Written informed consent was obtained from all participants in accordance with research protocols approved by the institutional review boards of Beth Israel Deaconess Medical Center and the Massachusetts Institute of Technology.

2.2. Reading-related tasks

Participants were asked to complete the following tasks inside the MRI scanner for blood oxygenation level-dependent (BOLD) signal acquisition; tasks were chosen based on well-recognized components of reading ability previously described in the dyslexia fMRI literature [15–18] and the known cognitive characteristics of the patient population with PNH [11]. Participants practiced each paradigm before the scanning session. During this training period, participants listened to the same directions that were presented before completing each task in the scanner. The practice session included one trial of each condition from each task. In the scanner, the button box was in the participant's right hand. Before beginning the scan, participants were reminded to remain as still as possible for the duration of the scan to prevent head motion. All the stimuli were visually presented in white font on a black

background on a rear-projection screen via PsychToolBox software [19,20]. The screen size, zoom, and focus were calibrated for each participant to ensure that the entire visual field of the projected images was visible through the mirror mounted on the head coil.

2.2.1. Phonological tasks

Participants completed print-mediated and picture-mediated phonological tasks that shared the same task demands but differed in the stimulus sets. Participants were presented visually with two words (print-mediated) or two line drawings (picture-mediated) simultaneously and were asked to indicate by button press whether the two stimuli matched (words were identical or drawings showed the same object) or whether the two stimuli rhymed. As a control condition, participants were presented visually with two sets of angled vertical lines (slash marks) and asked to indicate whether the two sets of stimuli matched. As a baseline condition, participants viewed a fixation cross for which no action was required. Accuracy and reaction time were measured.

The stimuli were matched based on the following criteria: written frequency, verbal frequency, number of letters, number of phonemes, number of syllables, and concreteness. The picture-mediated phonological task's stimuli were monochromatic image pairs on a black background. Specifically, the participants were instructed to determine matching or rhyming based on the word of the object the picture represented. For example, in a matched set, the picture pairs would both depict the same object, but the pictures themselves would be distinct representations of the item.

Each trial lasted 4 s, with 5 trials per block. Preceding each block was a 2-second instructional cue indicating whether the block would be a match or rhyme condition. Rest blocks showing a white fixation cross had a duration of 20 s per block. Each participant completed one run for each phonological task (print- or picture-mediated). Each run consisted of 30 trials per condition, with the total duration of the rest condition equaling the duration of a single condition.

2.2.2. Orthographic tasks

Participants were presented visually with two words, two strings consisting of symbols (Arabic written language characters), or two sets of angled vertical lines (∨) and were asked to indicate by button press whether the two stimuli matched. The control condition consisted of visual fixation on a cross. Accuracy and reaction time were measured.

Each stimuli pair was presented for 2.5 s and then followed by a question mark for 1.5 s for a total of 4 s per trial, with four trials per block. Rest conditions showing a white fixation cross lasted for 16 s. Each participant completed one run, consisting of 24 trials per condition, with the total duration of the rest condition being equal to the duration of a single condition.

2.2.3. Rapid automatized naming (RAN) tasks

Participants were presented with a 10 × 5 matrix of letters, numbers, or alternating letter–number stimuli (2-set). Rapid naming letter cards were adapted from the stimuli used by Misra et al. [17] and from the clinical RAN/RAS tool of rapid naming by Wolf and Denckla [21]. A series of numbers (2, 4, 6, 7, 9) were randomly organized into seven matrices for the rapid naming number condition. The 2-set rapid naming cards were created using randomly generated sequences of the same stimuli (a, d, o, p, s; 2, 4, 6, 7, 9) for seven matrices.

Participants were asked to name each individual item to themselves silently, from left to right, top to bottom, as quickly as possible without making mistakes, pressing a button to indicate completion of each line. Compliance and accuracy were not measured as the task was performed silently, but the time for completion of each line was recorded. The control condition consisted of visual fixation on a 10 × 5 matrix of crosses. The paradigm was presented using a blocked design with one card per block and seven blocks per condition (three rapid naming conditions).

2.3. Imaging acquisition

Imaging was performed using a Siemens 3-T MAGNETOM Trio Tim System with a commercial 12-channel matrix head coil (Siemens Medical Solutions, Erlangen, Germany). To minimize movement, tetrahedron-shaped foam pads were placed between the coil and either side of the participant's head.

Sagittal localizer scans were aligned to a multisubject atlas to derive automatic slice prescription for consistent head position across participants. High-resolution structural whole-brain images were acquired using a T1-weighted magnetization-prepared rapid-acquisition gradient-echo (MPRAGE) sagittal anatomical sequence (128 slices per slab, 256×256 matrix, 256-mm field of view (FOV), 1.33-mm slice thickness, 0.63-mm interslice gap, TR = 2530 ms, TI = 1100 ms, TE = 3.39 ms, flip angle = 7°).

Functional data were collected in an ascending interleaved acquisition using a continuously sampled gradient echo T2*-weighted EPI sequence sensitive to BOLD contrast. The gradient-echo EPI images were acquired with PACE, an online motion correction algorithm that minimizes movement-related artifact by adjusting the system gradients and the acquisition FOV between one whole brain acquisition and another for head movement [22]. Thirty-two sagittal slices parallel to the anterior commissure–posterior commissure (AC–PC) line were imaged providing whole brain coverage (voxel size: $3.1 \times 3.1 \times 4.0$ mm, 64×64 -mm matrix, 200-mm FOV, 4-mm slice thickness, 0.8-mm interslice gap, TR = 2000 ms, TE = 30 ms, flip angle = 90° , bandwidth = 2298 Hz/Px, echo spacing = 0.5 ms). At the beginning of each functional scan, five additional images (10-second duration) were discarded to allow for T1 equilibration. One functional run was collected for each phonological task (258 volumes, 8:46 min), orthographic task (245 volumes, 8:18 min), and RAN task (224 volumes, 7:38 min).

2.4. Imaging data analysis

Cortical reconstruction and parcellation of anatomical images were performed using Freesurfer v5.1.0 (<http://surfer.nmr.mgh.harvard.edu>). Functional data preprocessing and statistical analysis were performed using statistical parametric mapping software (SPM8; Wellcome Department of Cognitive Neurology, London, UK; <http://www.fil.ion.ucl.ac.uk/spm/software/spm8>) using workflows in Nipype v0.5 (<http://nipype.org/nipype>) [23]. Functional data were slice time-corrected using the first slice as the reference. Motion correction of the functional time series was achieved via six degrees-of-freedom rigid-body affine transformation with trilinear interpolation to align each slice to the mean functional volume using the algorithm in SPM8. Data were not spatially normalized because of the unique anatomical pattern of gray matter heterotopia in each participant. Images were spatially smoothed using a Gaussian filter (4-mm full width at half maximum) to decrease uncorrelated spatial noise. For each participant, the mean functional volume and the T1-weighted structural image were coregistered via a six degrees-of-freedom rigid-body affine transformation with trilinear interpolation using *bbregister* with FSL affine initialization optimized for T2-weighted images [24].

First-level analyses were performed in participant-native space because of the unique heterotopia anatomy. The stimuli for each imaging task were modeled as box-car functions with widths equal to block durations and convolved with the canonical hemodynamic response function from SPM8. A high-pass filter (cutoff = 128 s) was used on the model to reduce the impact of physiological noise. Outlier image volumes in the BOLD time series were identified using ART (www.nitrc.org/projects/artifact_detect) based on either the mean intensity of image volume greater than 3 standard deviations from the mean intensity of the time series or composite head motion greater than 1 mm based on scan-to-scan movement. Data were analyzed using a fixed effects model that accounted for motion effects by regressing the six

motion parameters (x, y, z, pitch, roll, and yaw) for each individual by task, and included outlier scans as nuisance regressors (i.e., covariates which consist of all zeros and a one for the artifactual time point). A voxelwise threshold of $p < 0.05$ (clusterwise false discovery rate corrected for multiple comparisons at $p < 0.05$) and a cluster extent of 10 mm³ or more voxels were used to detect significant individual activations for each contrast. Functional image volumes were masked to include only brain voxels based on an anatomical mask created by binarizing and dilating by one voxel the FreeSurfer *aparc + aseg.mgz* volume transformed from each individual's anatomical to functional space.

The Freeview module of the Freesurfer suite was then used to identify all instances in which significant BOLD activation overlapped with manually outlined regions of interest (ROIs) representing the heterotopic nodules. For each task contrast in each participant in which heterotopia activation was identified, the regions of the cerebral cortex that showed coactivation with heterotopia were catalogued according to a previously described anatomical scheme and compared with cortical regions previously shown to share resting-state functional connectivity with the heterotopia in question [13].

2.5. Imaging artifact detection

The percentage of images identified as outliers, based on intensity or motion, was minimal. The mean percentages of images identified as intensity outliers out of the total number of images acquired were as follows by task: phonological print-mediated ($M = 0.48\%$, $SD = 0.50\%$), phonological picture-mediated ($M = 0.78\%$, $SD = 0.78\%$), orthographic ($M = 0.56\%$, $SD = 0.69\%$), and RAN ($M = 0.67\%$, $SD = 0.41\%$). The mean percentages of images identified as motion outliers out of the total number of images acquired were as follows by task: phonological print-mediated ($M = 0.87\%$, $SD = 2.47\%$), phonological picture-mediated ($M = 1.26\%$, $SD = 3.41\%$), orthographic ($M = 0.26\%$, $SD = 0.37\%$), and RAN ($M = 0.56\%$, $SD = 1.14\%$).

2.6. Imaging-behavioral analyses and statistical methods

Performance scores on behavioral tasks and the relationships between functional imaging results and behavioral performance were analyzed using InStat software (GraphPad, La Jolla, CA) and SPSS Statistics software (IBM, Armonk, NY). Statistical significance was assessed at a threshold of $\alpha = 0.05$ for all comparisons.

3. Results

3.1. Participant characteristics and task performance

Eight participants (six females) with PNH, all of whom had a history of complex partial seizures and an identified impairment in reading fluency, were enrolled (mean age: 29.6 years, range: 19–42). Detailed demographic, cognitive, radiological, and clinical epilepsy-related characteristics of these participants have been previously reported [11,13].

Repeated-measures analysis of variance (ANOVA) was used to analyze results for accuracy and reaction time for each task, followed by post hoc comparisons for significant main effects (see Table 1 for means and standard deviations). For the print-mediated phonological task (print word rhyming, print word matching, line matching), participant accuracy scores ($F(2, 14) = 7.707$, $p < 0.006$) and reaction times ($F(2, 14) = 6.194$, $p = 0.012$) differed significantly across conditions. Post hoc comparisons for the print-mediated phonological task showed the highest accuracy for word matching and shorter reaction times for word matching as compared to line matching. The picture-mediated phonological task (picture word rhyming, picture word matching, line matching), showed significant accuracy ($F(2, 6) = 19.90$, $p = 0.002$) and reaction time differences ($F(2, 14) = 26.773$, $p = 0.000016$) as well. Post hoc comparisons for the picture-mediated phonological

Table 1
Behavioral performance on reading-related tasks in periventricular nodular heterotopia participants.

fMRI task	Percentage of accuracy, mean (SD)	Reaction time in ms, mean (SD)
<i>Phonological</i>		
Picture-mediated		
Word match	98.75 (1.72)	1625.75 (376.44)
Word rhyme	84.58 (7.55)	2258.37 (170.51)
Print-mediated		
Word match	97.92 (1.73)	1396.68 (487.53)
Word rhyme	90.00 (5.04)	1715.66 (260.32)
<i>Orthographic</i>		
Word match	98.96 (2.95)	1426.89 (675.63)
Line match	94.27 (8.31)	1745.61 (647.31)
Symbol match	93.23 (5.43)	1910.16 (544.17)
<i>RAN</i>		
Letters		3598.27 (797.25) ^a
Numbers		3629.07 (1057.29) ^a
Two-set		3949.32 (1003.46) ^a

Abbreviations: SD = standard deviation; ms = milliseconds; RAN = rapid automatized naming.

^a For RAN tasks, time represents that required to complete silent reading of one line of the stimuli matrix.

tasks showed the highest accuracy for word matching compared to both word rhyming and line matching and the longest reaction times for word rhyming compared to the two other conditions. On the orthographic tasks, accuracy was comparable across conditions ($F(3, 21) = 1.728, p = 0.192$), but reaction time differences ($F(3, 21) = 12.835, p = 0.000055$) were driven by the fastest word matching performance compared to all other conditions. The RAN task performance differences ($F(2, 14) = 10.053, p = 0.002$) were driven by slower performance on the two-set condition compared to the letter and number conditions.

3.2. Heterotopia activation in association with reading-related tasks

Robust BOLD activation was seen in all participants across our panel of tasks, particularly in contrasts involving an active task condition compared to a visual fixation control condition. In order to ensure the specificity of activation and test the hypothesis that the heterotopic gray matter is integrated into discrete functional circuits, we analyzed seven primary task contrasts, chosen to highlight core components of reading ability (based on prior fMRI studies) and specific aspects of reading fluency, a known impairment in this patient cohort.

Six of the eight (75%) participants with PNH showed evidence of significant BOLD activation within at least one region of gray matter heterotopia (either entirely within or substantially overlapping a heterotopic nodule) in association with at least one of the seven primary task contrasts (Table 2). In five participants, multiple tasks elicited heterotopia activation. In three participants, differing heterotopic nodules were activated during different tasks.

Among the seven primary task contrasts, six (86%) elicited heterotopia activation within at least one participant. The two task contrasts with the largest number of examples of heterotopia activation (four participants each) were rapid number naming and rapid two-set naming, while rapid letter naming was associated with such activation in two participants. The phonological task contrast of picture-mediated word rhyming vs. word matching also elicited heterotopia activation within two participants.

In total, 15 instances of heterotopic gray matter activation were seen, and in all cases, simultaneous coactivation within discrete regions of the cerebral cortex was seen. In nine instances (60%), the cortex directly overlying the heterotopic nodule was coactivated. In 11 instances (73%), coactivated regions of the cortex (whether directly anatomically overlying or not) included those that had previously been demonstrated to

Table 2
Functional activation within periventricular heterotopic nodules during performance of reading-related tasks.

Participant	Age (yr)/handedness/sex	Phonological task contrasts			Orthographic task contrasts		Rapid naming task contrasts			Two-set vs. rest
		Picture rhyme vs. match	Print rhyme vs. match	Word match vs. line match	Word match vs. symbol match	Letters vs. rest	Numbers vs. rest			
1	32/R/F	None	None	L anterior nodule, with the overlying cortex (Fig. 2A)	None	None	None	None	R anterior nodule, with overlying and mult B cortical regions ^a (Fig. 3C)	
2	42/R/M	L posterior nodule, with mult B cortical regions ^a (Fig. 1A)	None	None	None	L posterior nodule, with overlying and mult B cortical regions ^a	R anterior nodule, with overlying cortex ^a	None	None	
3	27/R/F	None	None	None	None	None	None	None	None	
4	27/R/F	R anterior nodule, with the overlying and contra posterior cortex (Fig. 1B)	None	None	None	R anterior nodule, with the overlying and contra homologous cortex ^a (Fig. 3A)	R anterior nodule, with the overlying and contra homologous cortex ^a	None	R anterior nodule, with the contra homologous cortex ^a	
5	29/R/F	None	None	None	R anterior nodule, with mult B cortical regions ^a (Fig. 2B)	None	None	None	None	
6	21/R/M	None	None	None	None	None	L anterior nodule, with the overlying and contra homologous cortex (Fig. 3B)	L anterior nodule, with the overlying and contra homologous cortex	L anterior nodule, with the overlying and contra homologous cortex	
7	40/R/F	None	None	None	None	None	L and R posterior nodules, with mult B cortical regions ^a	L posterior nodule, with mult B cortical regions ^a	L posterior nodule, with mult B cortical regions ^a	
8	19/R/F	None	None	None	None	None	None	None	None	

Abbreviations: yr = years; L = left; R = right; F = female; M = male; B = bilateral; mult = multiple; contra = contralateral.
^a Cortical regions included those with demonstrated resting-state functional connectivity to indicated region of heterotopia as well [13].

have functional connectivity to the activated heterotopic nodule in resting-state BOLD imaging [13].

3.2.1. Heterotopia activation in association with phonological tasks

The contrast of the picture-mediated word-rhyming task and word-matching task, which highlights the neural basis of phonological processing, demonstrated BOLD activation within the heterotopic gray matter in two out of eight participants. Activation was seen within a nodule of gray matter along the posterior wall of the left lateral ventricle in Participant 2 (Table 2, Fig. 1A). Coactivation was seen within multiple regions of the ipsilateral and contralateral cortex, particularly in the frontal lobes; one of these regions had been shown previously to have functional connectivity to that specific nodule in the resting state. Participant 4 demonstrated activation within a right anterior heterotopic nodule in this task contrast, with coactivation within the overlying cortex and a region of the contralateral posterior cortex (Fig. 1B). The contrast of the print-mediated word-rhyming task and word-matching task did not show evidence of heterotopia activation in any participants.

3.2.2. Heterotopia activation in association with orthographic tasks

Two of eight participants demonstrated heterotopia activation for tasks of orthographic processing. The contrast of the word-matching task and the line-matching task, which highlights the neural basis of orthographic processing, demonstrated BOLD activation within a nodule of gray matter heterotopia along the anterior wall of the left lateral ventricle in Participant 1 (Table 2, Fig. 2A). Coactivation was seen within a region of the overlying cortex in the left frontal lobe. The contrast of the word-matching task and the symbol-matching task, which also highlights orthographic processing, demonstrated BOLD activation within a right anterior heterotopic nodule in Participant 5 (Fig. 2B), with coactivation of multiple bilateral cortical regions, including those that had been shown to have resting-state functional connectivity to that specific nodule previously. These contrasts did not show evidence of heterotopia activation in the other participants.

3.2.3. Heterotopia activation in association with RAN tasks

Five of eight participants demonstrated heterotopia activation for RAN tasks. The contrast between the rapid letter-naming task and a rest condition with visual fixation demonstrated BOLD activation within a right anterior heterotopic nodule in Participant 4 (Table 2, Fig. 3A). Coactivation was seen within the overlying right frontal cortex and a discrete region of the homologous contralateral cortex, two regions

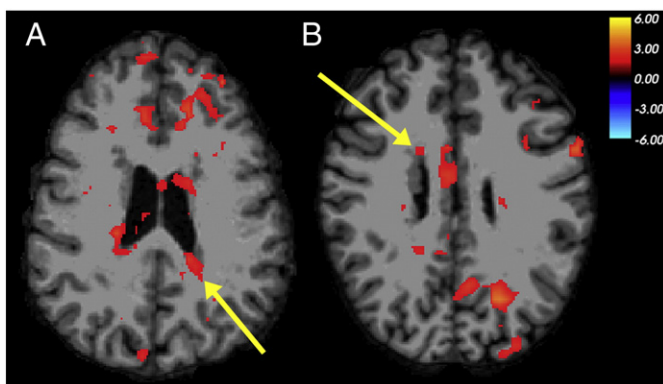

Fig. 1. Coactivation of nodular heterotopia with multiple cortical regions in phonological processing. Examples of BOLD activation seen in the periventricular nodules of gray matter and multiple regions of the cerebral cortex, in a functional contrast between picture-mediated word-rhyming and word-matching judgments as performed by individuals with PNH. (A) Left posterior heterotopia activation (arrow), with coactivation in the bilateral frontal cortex in Participant 2. (B) Right frontal heterotopia activation (arrow), with coactivation in the contralateral posterior cortex in Participant 4. The color scale represents the t-statistic for a significant contrast at each voxel. The right side of the images represents the left side of the brains.

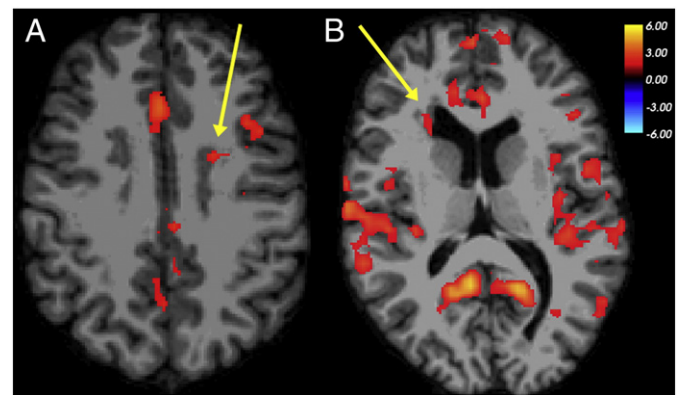

Fig. 2. Coactivation of nodular heterotopia with overlying cortex and other cortical regions in orthographic processing. Examples of BOLD activation seen in the periventricular nodules of gray matter and regions of the cerebral cortex, in functional contrasts between word-matching and control conditions as performed by individuals with PNH. (A) Left frontal heterotopia activation (arrow), with coactivation of the overlying cerebral cortex in the left frontal lobe, in word-matching > line-matching contrast in Participant 1. (B) Right frontal heterotopia activation (arrow), with coactivation of multiple bilateral cortical regions, in word-matching > symbol-matching contrast in Participant 5. The color scale represents the t-statistic for a significant contrast at each voxel. The right side of the images represents the left side of the brains.

that had been shown to have resting-state functional connectivity to that nodule previously. A similar pattern of activation was seen in this participant with rapid number naming and rapid two-set naming as well. The rapid letter-naming contrast also demonstrated activation within a left posterior nodule in Participant 2, with coactivation seen in the overlying cortex and multiple other regions. With rapid number naming and rapid two-set naming, Participant 6 (Fig. 3B) and Participant 7 demonstrated activation within regions of periventricular heterotopia, as well as within multiple regions of the cortex bilaterally. With rapid 2-set naming, Participant 1 demonstrated activation within a right anterior nodule, as well as the overlying cortex and multiple other cortical regions (Fig. 3C).

4. Discussion

Here, we report a systematic investigation of the functionality of heterotopic gray matter in the unique developmental brain malformation of PNH, a model condition for the study of aberrant neural circuitry and its contribution to epilepsy and reading difficulties. Using a panel of reading-related behavioral tasks chosen because of the known deficits in patients with this disorder, we found evidence of functional activation within periventricular nodules across multiple participants using multiple types of tasks. In most instances of heterotopia activation, regions of the overlying cortex (and often the contralateral homologous cortex) were coactivated with the deep nodules, and these were usually cortical regions that had already been shown to have resting-state functional connectivity to the specific nodules in question. Aberrant heterotopia activation was seen more commonly in association with tasks shown to be more challenging in this patient population.

We previously demonstrated that there is aberrant structural connectivity and resting-state functional connectivity between periventricular heterotopic nodules and overlying regions of the cerebral cortex [13], and others have demonstrated, in isolated instances, BOLD evidence of coactivation between gray matter heterotopia and the cortex during the performance of particular functional tasks [25] or in association with interictal epileptiform discharges on EEG [12]. The current study goes further by demonstrating that standard behavioral tasks representing key components of a ubiquitous language function (reading) are associated with the activation of heterotopia across multiple anatomical locations in multiple participants using a strict statistical threshold. This evidence that heterotopia are integrated into functional

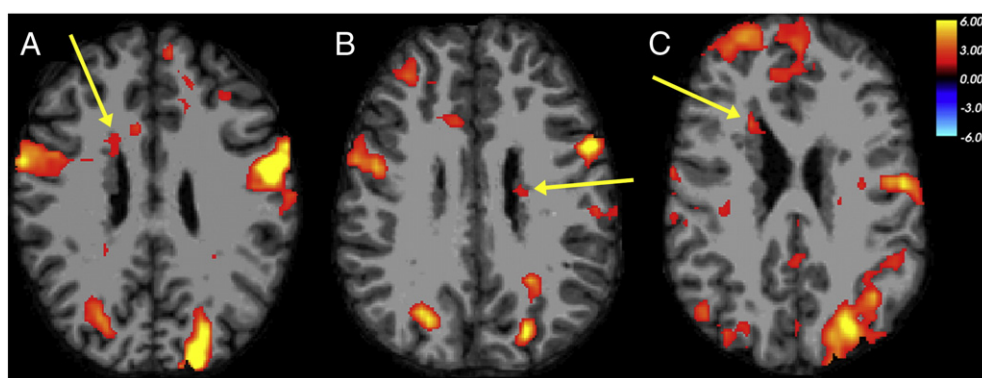

Fig. 3. Coactivation of nodular heterotopia with the overlying cortex and the homologous contralateral cortex in RAN. Examples of BOLD activation seen in the frontal periventricular nodules of gray matter and multiple regions of the cerebral cortex, in functional contrasts between rapid-silent naming and rest conditions as performed by individuals with PNH. (A) Right frontal heterotopia activation (arrow), with coactivation of the overlying cortex and the homologous contralateral region of the cortex, during the rapid letter-naming task in Participant 4. (B) Left posterior frontal heterotopia activation (arrow), with similar coactivation, during the rapid number-naming task in Participant 6. (C) Right frontal heterotopia activation (arrow), with coactivation of the overlying frontopolar cortex, during the rapid two-set naming task in Participant 1. The color scale represents the t-statistic for a significant contrast at each voxel. The right side of the images represents the left side of the brains.

cortical circuits represents an important advance in our understanding of how neuronal migration disorders affect physiological cerebral function.

Our use of reading-related functional tasks is based on the specific behavioral phenotype that has been noted in patients with PNH, particularly in the singular defect in reading fluency seen in this disorder [11]. Our findings raise the possibility that the altered neural basis of these tasks, including the activation of periventricular nodules, is causally associated with the reading fluency deficits seen in this disorder. Indeed, the most common examples of aberrant activation occurred with tasks involving RAN, a skill which represents the cardinal impairment seen in patients with PNH-associated reading disability, as well as the task involving picture-mediated word rhyming, on which our participants showed the lowest accuracy and longest reaction times among the binary judgment tasks. However, whether active neurons within the heterotopia might serve adaptive or compensatory roles in such behavioral tasks, rather than maladaptive or pathological roles, cannot be answered by these methods; it is not known, for example, whether regions of heterotopia and the cortex that are coactive have an excitatory or inhibitory relationship with each other.

There is evidence in the literature regarding the patterns of neural activation seen during the performance of tasks representing elemental components of reading. For example, orthographic tasks involving word matching have typically been linked to preferential activation within bilateral ventral posterior brain regions, but particularly in the left occipitotemporal region now known as the visual word form area [26,27]. By contrast, tasks involving word rhyming and other processes that invoke predominantly phonological skills are associated with activation within a more dorsal system that includes the perisylvian cortex and the left inferior frontal gyrus [18,28]. Finally, RAN tasks appear to recruit a network of cortical regions located in both ventral and dorsal reading systems [17].

In individuals with developmental dyslexia, diverse and, in some cases, conflicting reading-related fMRI data have given support to a number of competing theories regarding the neurobiological basis of reading disability [29]. Our results here demonstrate that unique developmental anomalies of cerebral anatomy can lead to distinct functional alterations that are associated with a form of dyslexia. Notably, there was no consistent association between the anatomical location of the activated regions of heterotopia or the cortex and the type of reading-related task during which such aberrant circuit activation was seen, supporting previous volumetric evidence that the neural correlates of these and other cognitive functions may be different in the setting of neuronal migration failure [30].

There are a number of limitations to our work. First, although PNH represents a model brain disorder for aberrant neuronal circuitry in

epilepsy and reading disability, its uniqueness may restrict the broader applicability of our findings. However, there is growing evidence that many other forms of focal epilepsy, even acquired in origin (such as after traumatic brain injury), are associated with the progressive development of aberrant connectivity [31]. The standard interpretation of BOLD signal activation may be inappropriate in the setting of a cortical malformation given the possibility of altered venous drainage [32], but this appears unlikely to affect discrete periventricular nodules, as opposed to large regions of schizencephaly or polymicrogyria. By its nature, the use of task-based fMRI limits our ability to test the broad hypothesis that heterotopia are integrated into any functional circuits, since the specific tasks assessed do not represent the range of mappable functions across the cortex. Nevertheless, the fact that even with these limited tasks, discrete examples of heterotopia coactivation with cortex were seen across multiple participants suggests that functional integration of heterotopia occurs regularly and not just in isolated circumstances [25,33]. The interpretation of BOLD fMRI can also be limited when behavioral performance on a task is suboptimal. The demonstration of heterotopia activation in the attempted performance of these reading-related tasks, whether successful or not, though, is still consistent with the notion that functional integration of the heterotopia could be either compensatory or maladaptive. Finally, the variability in robustness of BOLD activation in fMRI limits the definitiveness of our conclusions about the relationship of heterotopia activation to task performance, since the “background” level of activation is not constant across participants or across tasks.

Our findings have implications for our broader understanding of other forms of developmental brain anomalies and, indeed, disorders of epilepsy and cognition more generally. The notion that developmental dyslexia at its heart may be a disorder of cortical dysplasia and aberrant neuronal circuits has its origins in pathological studies of dyslexia from decades ago [34]. With increasing recognition of the importance of comorbid learning difficulties in patients with epilepsy [35], our results provide additional support for the idea that functionally altered neural circuits may be a common mechanism that underlies both a tendency toward seizures and an impairment in cognitive function. In the future, tailored therapeutic options targeted toward defects of aberrant connectivity may hold promise in the treatment of both epilepsy and some of its associated comorbidities.

Acknowledgments

We thank our participants and their families for their participation, without which this study could not have been completed. We thank Tyler Perrachione, Jack Murtagh, and Kelly Halverson for assistance. Scanning was conducted at the Athinoula A. Martinos Imaging Center

at McGovern Institute for Brain Research, MIT. BSC was supported by the National Institutes of Health/National Institute of Neurological Disorders and Stroke (R01 NS073601), the Epilepsy Foundation, and the William F. Milton Fund of Harvard University.

References

- [1] Scharfman HE. The neurobiology of epilepsy. *Curr Neurol Neurosci Rep* 2007;7:348–54.
- [2] Badawy RAB, Harvey AS, Macdonell RAL. Cortical hyperexcitability and epileptogenesis: understanding the mechanisms of epilepsy – part 1. *J Clin Neurosci* 2009;16:355–65.
- [3] Spencer SS. Neural networks in human epilepsy: evidence of and implications for treatment. *Epilepsia* 2002;43:219–27.
- [4] Chang BS, Lowenstein DH. Mechanisms of disease: epilepsy. *N Engl J Med* 2003;349:1257–66.
- [5] Klingberg T, Hedehus M, Temple E, Salz T, Gabrieli JDE, Moseley ME, et al. Microstructure of temporo-parietal white matter as a basis for reading ability: evidence from diffusion tensor magnetic resonance imaging. *Neuron* 2000;25:493–500.
- [6] Aghakhani Y, Kinay D, Gotman J, Soualmi L, Andermann F, Olivier A, et al. The role of periventricular nodular heterotopia in epileptogenesis. *Brain* 2005;128:641–51.
- [7] Tassi L, Colombo N, Cossu M, Mai R, Francione S, Lo Russo G, et al. Electroclinical, MRI and neuropathological study of 10 patients with nodular heterotopia, with surgical outcomes. *Brain* 2005;128:321–37.
- [8] Battaglia G, Granata T. Periventricular nodular heterotopia. In: Sarnat HB, Curatolo P, editors. *Handbook of clinical neurology. Malformations of the nervous system*. Amsterdam: Elsevier Inc.; 2008. p. 177–89.
- [9] Fox JW, Lamperti ED, Ekşioğlu YZ, Hong SE, Feng Y, Graham DA, et al. Mutations in filamin 1 prevent migration of cerebral cortical neurons in human periventricular heterotopia. *Neuron* 1998;21:1315–25.
- [10] Chang BS, Ly J, Appignani B, Bodell A, Apse KA, Ravenscroft RS, et al. Reading impairment in the neuronal migration disorder of periventricular nodular heterotopia. *Neurology* 2005;64:799–803.
- [11] Chang BS, Katzir T, Liu T, Corriveau K, Barzillai M, Apse KA, et al. A structural basis for reading fluency: white matter defects in a genetic brain malformation. *Neurology* 2007;69:2146–54.
- [12] Archer JS, Abbott DF, Masterton RA, Palmer SM, Jackson GD. Functional MRI interactions between dysplastic nodules and overlying cortex in periventricular nodular heterotopia. *Epilepsy Behav* 2010;19:631–4.
- [13] Christodoulou JA, Walker LM, Del Tufo SN, Katzir T, Gabrieli JDE, Whitfield-Gabrieli S, et al. Abnormal structural and functional brain connectivity in gray matter heterotopia. *Epilepsia* 2012;53:1024–32.
- [14] Oldfield RC. The assessment and analysis of handedness: the Edinburgh inventory. *Neuropsychologia* 1971;9:97–113.
- [15] Booth JR, Burman DD, Meyer JR, Gitelman DR, Parrish TB, Mesulam MM. Relation between brain activation and lexical performance. *Hum Brain Mapp* 2003;19:155–69.
- [16] Booth JR, Burman DD, Meyer JR, Gitelman DR, Parrish TB, Mesulam MM. Development of brain mechanisms for processing orthographic and phonologic representations. *J Cogn Neurosci* 2004;16:1234–49.
- [17] Misra M, Katzir T, Wolf M, Poldrack RA. Neural systems for rapid automatized naming in skilled readers: unraveling the RAN–reading relationship. *Sci Stud Read* 2004;8:241–56.
- [18] Pugh KR, Shaywitz BA, Shaywitz SE, Constable RT, Skudlarski P, Fulbright RK, et al. Cerebral organization of component processes in reading. *Brain* 1996;119:1221–38.
- [19] Brainard DH. The psychophysics toolbox. *Spat Vis* 1997;10:433–6.
- [20] Pelli DG. The videotoolbox software for visual psychophysics: transforming numbers into movies. *Spat Vis* 1997;10:437–42.
- [21] Wolf M, Denckla MB. Rapid Automatized Naming and Rapid Alternating Stimulus Tests (RAN/RAS). Austin, TX: Pro-Ed; 2005.
- [22] Thesen S, Hied O, Mueller E, Schad LR. Prospective acquisition correction for head motion with image-based tracking for real-time fMRI. *Magn Reson Med* 2000;44:457–65.
- [23] Gorgolewski K, Burns CD, Madison C, Clark D, Halchenko YO, Waskom ML, et al. Nipype: a flexible, lightweight and extensible neuroimaging data processing framework. *Front Neuroinform* 2011;5:13.
- [24] Dale AM, Fischl B, Sereno MI. Cortical surface-based analysis. I. Segmentation and surface reconstruction. *Neuroimage* 1999;9:179–94.
- [25] Janszky J, Ebner A, Kruse B, Mertens M, Jokeit H, Seitz RJ, et al. Functional organization of the brain with malformations of cortical development. *Ann Neurol* 2003;53:759–67.
- [26] McCandliss BD, Cohen L, Dehaene S. The visual word form area: expertise for reading in the fusiform gyrus. *Trends Cogn Sci* 2003;7:293–9.
- [27] Nestor A, Behrmann M, Plaut DC. The neural basis of visual word form processing: a multivariate investigation. *Cereb Cortex* 2013;23:1673–84.
- [28] Poldrack RA, Wagner AD, Prull MW, Desmond JE, Glover GH, Gabrieli JD. Functional specialization for semantic and phonological processing in the left inferior prefrontal cortex. *Neuroimage* 1999;10:15–35.
- [29] Habib M. The neurological basis of developmental dyslexia: an overview and working hypothesis. *Brain* 2000;123:2373–99.
- [30] Walker LM, Katzir T, Liu T, Ly J, Corriveau K, Barzillai M, et al. Gray matter volumes and cognitive ability in the epileptogenic brain malformation of periventricular nodular heterotopia. *Epilepsy Behav* 2009;15:456–60.
- [31] Timofeev I, Bazhenov M, Avramescu S, Nita DA. Post-traumatic epilepsy: the roles of synaptic plasticity. *Neuroscientist* 2010;16:19–27.
- [32] Chang BS, Walsh CA. Mapping form and function in the human brain: the emerging field of functional neuroimaging in cortical malformations. *Epilepsy Behav* 2003;4:618–25.
- [33] Wagner J, Elger CE, Urbach H, Bien CG. Electric stimulation of periventricular heterotopia: participation in higher cerebral functions. *Epilepsy Behav* 2009;14:425–8.
- [34] Galaburda AM, Sherman GF, Rosen GD, Aboitiz F, Geschwind N. Developmental dyslexia: four consecutive patients with cortical anomalies. *Ann Neurol* 1985;18:222–33.
- [35] Hermann B, Meador KJ, Gaillard WD, Cramer JA. Cognition across the lifespan: antiepileptic drugs, epilepsy, or both? *Epilepsy Behav* 2010;17:1–5.